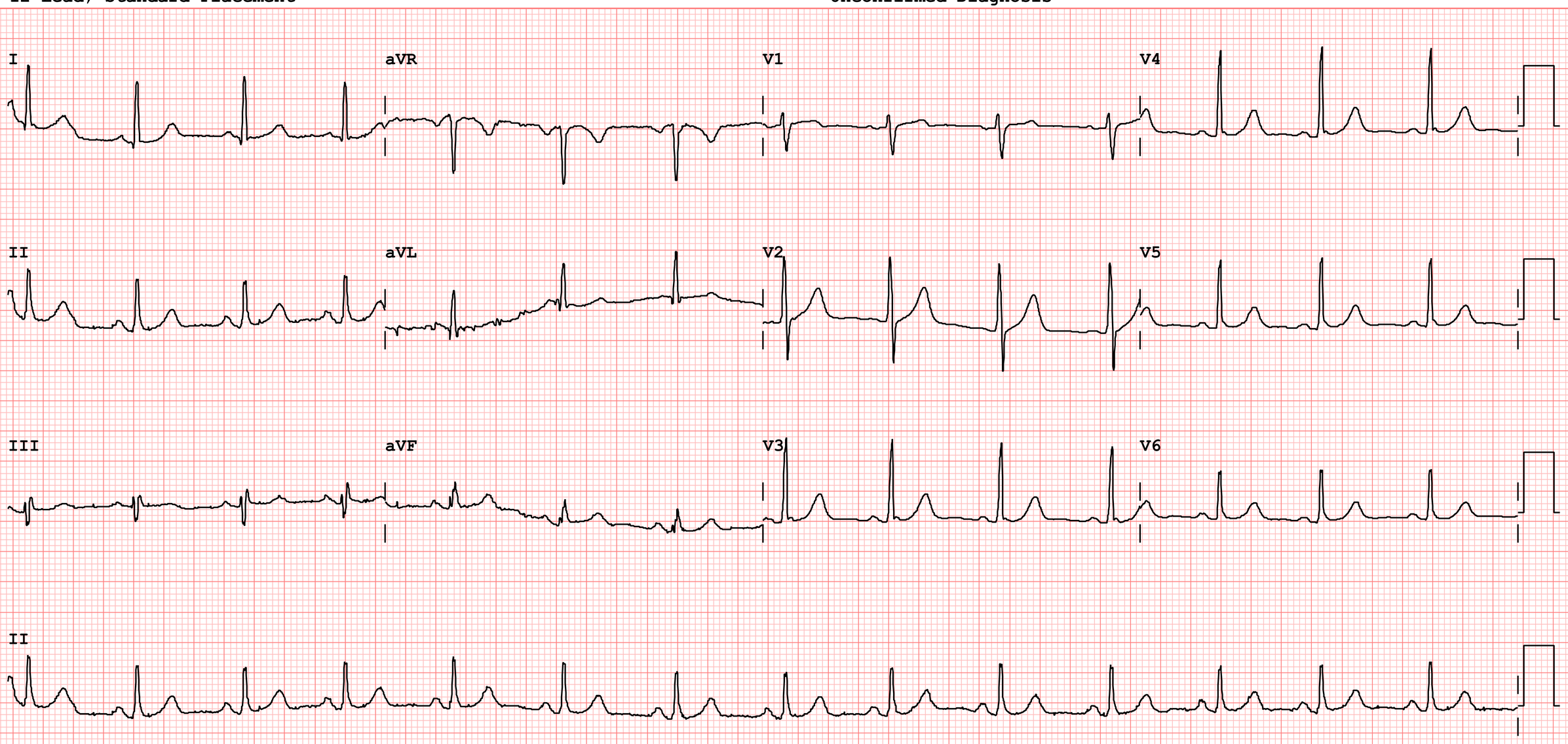
THAKKALAPALLY SAMPATH RAO 30/09/2020 15:47:06

57 Years Male SRINIVASA HEART CENTRE,HNK,WGL.

Rate	84	. SINUS RHYTHM	normal P axis, V-rate 50- 99
RR	714	. ABNORMAL R-WAVE PROGRESSION, EARLY TRANSITION	QRS area>0 in V2
PR	134		
QRSD	81		
QT	343		
QTcB	406		
QTcF	384		
--AXIS--			
P	60		
QRS	35		
T	49		

- OTHERWISE NORMAL ECG -

12 Lead; Standard Placement Unconfirmed Diagnosis



Device: Speed: 25 mm/sec Limb: 10 mm/mV Chest: 10.0 mm/mV F 60~ 0.15-150 Hz 100B CL P?